

# Finalist: Pulmonary Artery CTA

Hokkaido University Hospital

Japan

Hiroshi Arai & Team

“IMR images are very effective to understand the orientation of pulmonary vessels will be used during an operation. We achieved lower dose than the radiation dose of routine dose chest CT.”

## Parameters:

28 mL of contrast

Scanner: iCT

kVp: 100

mAs: 176

Dose: 3.9 mSv

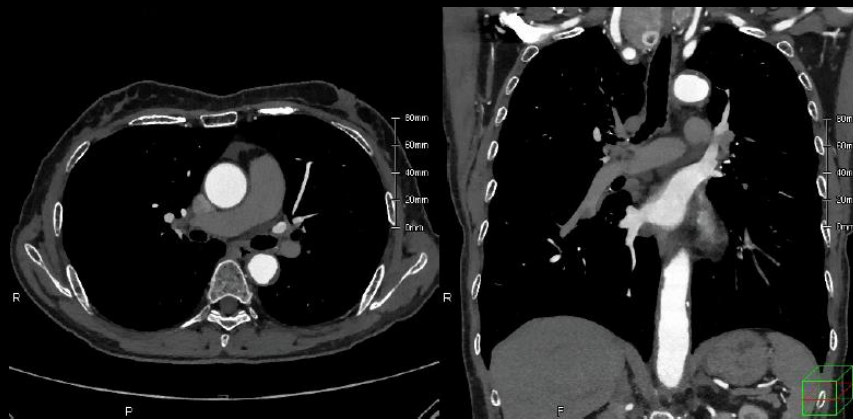

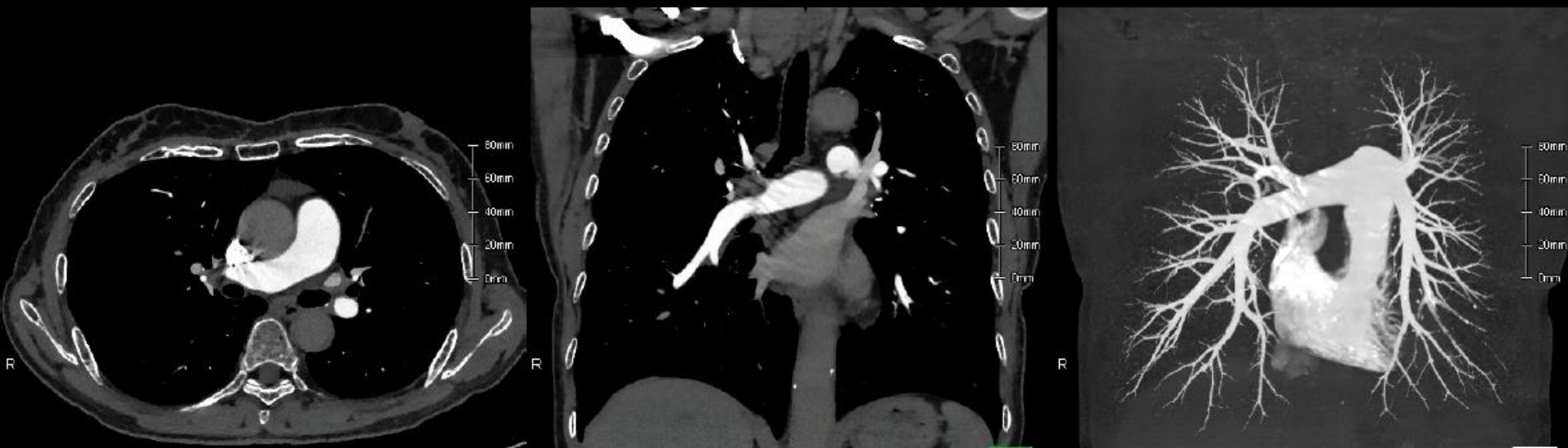

Fig.2 IMR Pulmonary Artery images (Left: Axial, Center: Coronal, Right: MIP, All of images' reconstructed by IMR Routine LV1)

Comment: TBT (Test bolus tracking method) is able to get best phase of pulmonary artery.



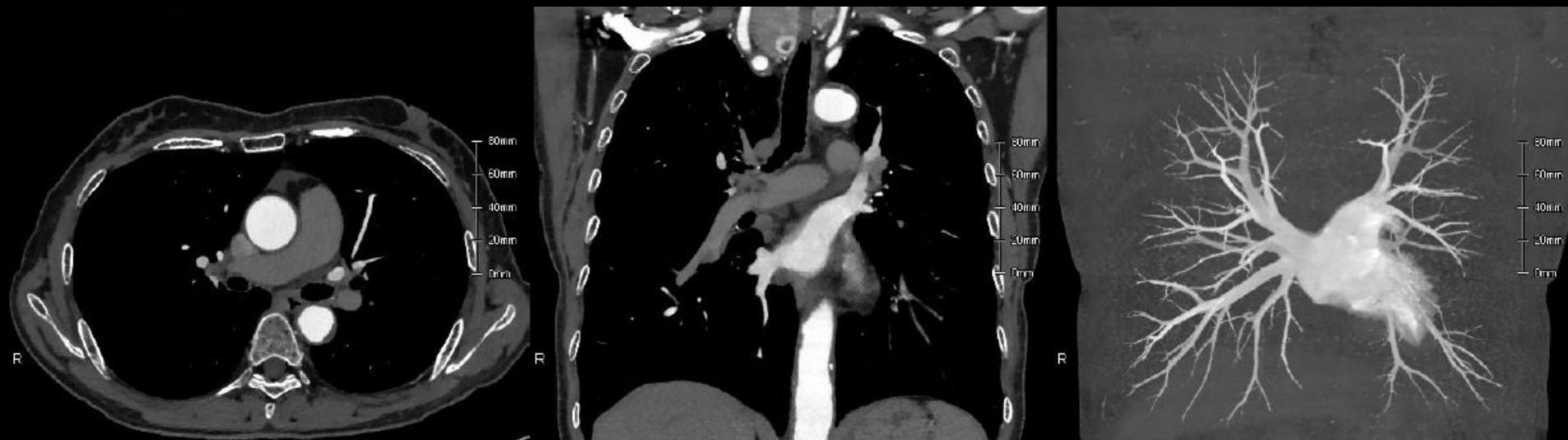

IMR Pulmonary Vein images ((Left: Axial, Center: Coronal, Right: MIP, All of images' reconstructed by IMR Routine LV1) Comment: TBT is able to get best phase of pulmonary vein.